



Spot diagnosis revealed...



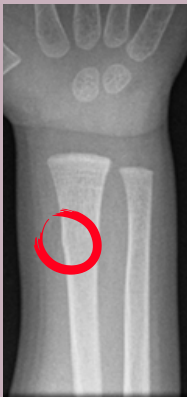

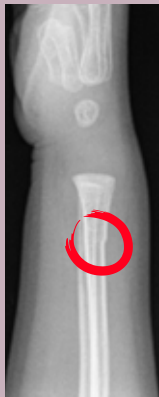

Answer:

Buckle fracture

Links to further reading:

[NICE Fractures \(non-complex\): assessment and management](#)

Winner of spot diagnosis:

Gill Bell

